

Axial CTs of pelvis demonstrating a right obturator hernia with associated small bowel obstruction.

The patient presented with vomiting, colicky abdominal pain and pain along the inside of the right thigh due to pressure on the obturator nerve in the obturator foramen

Obturator hernia



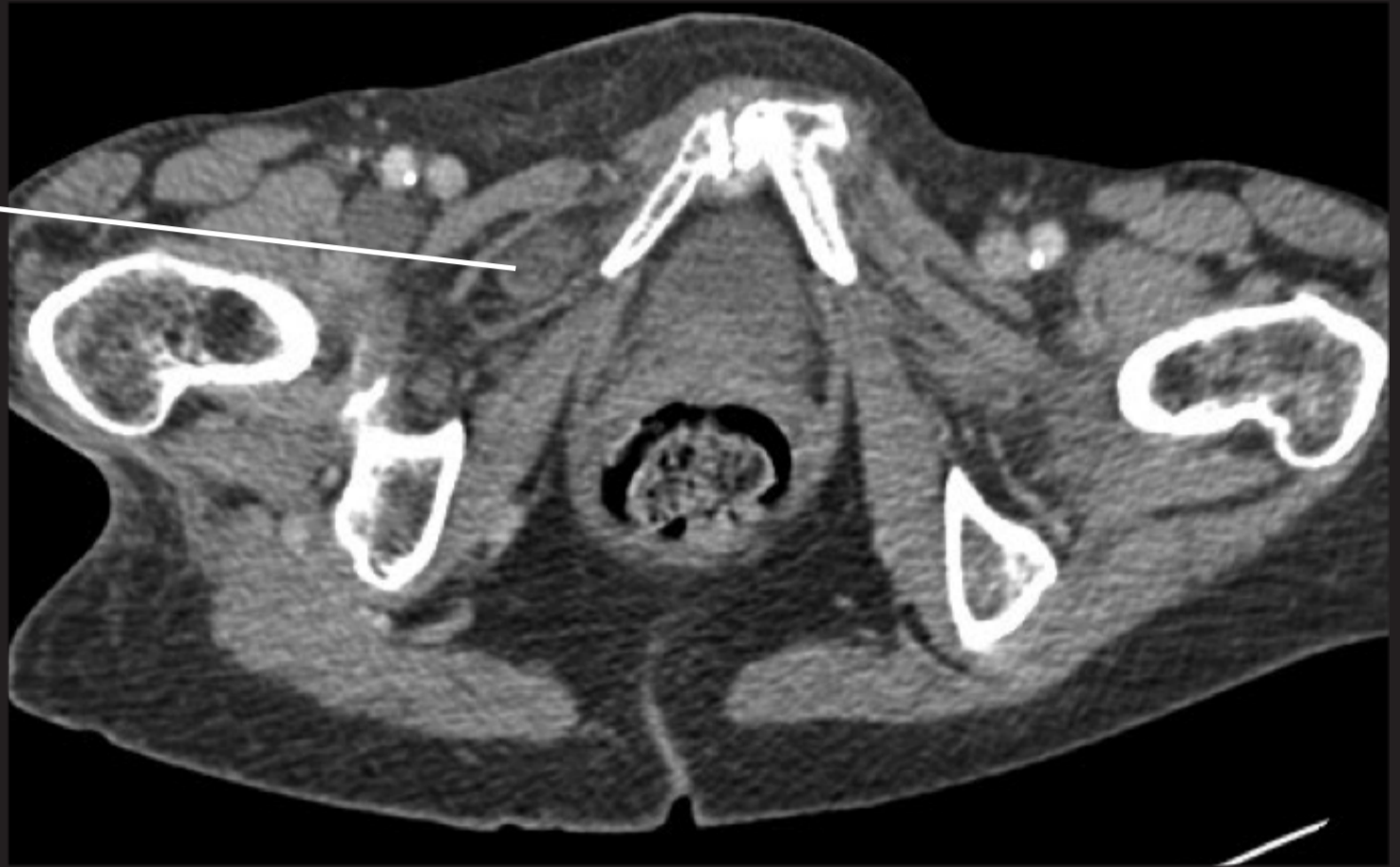

Dilated obstructed small bowel

